

DEEP MILLER CLASS II RECESSION

CLINICAL CASE PROVIDED BY PROF ANTON SCULEAN, UNIVERSITY OF BERNE, SWITZERLAND



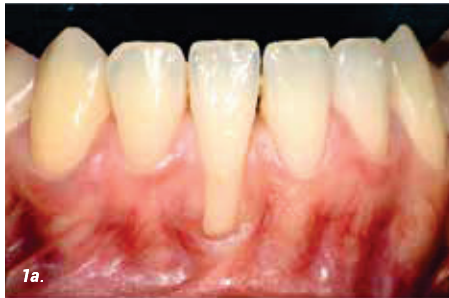

1a. Baseline



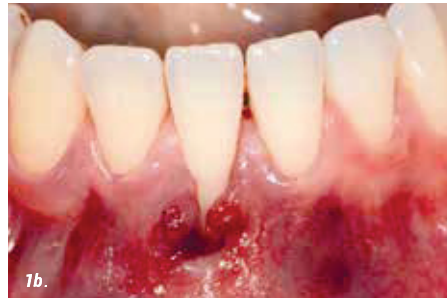

1b. Tunnel



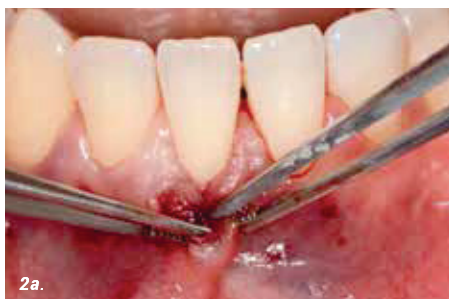

2a. Mobilized tunnel



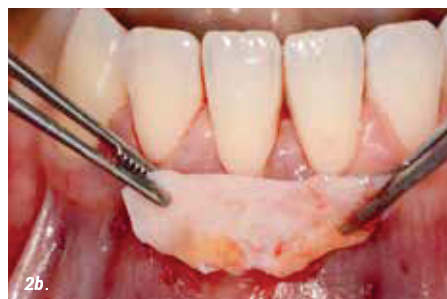

2b. Connective tissue graft (CTG)



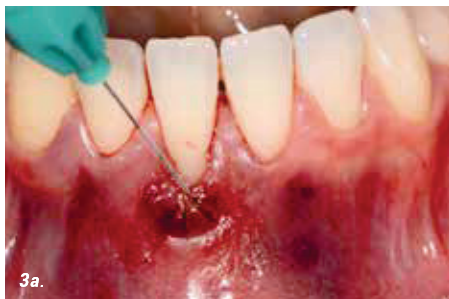

3a. Application of HYADENT BG.



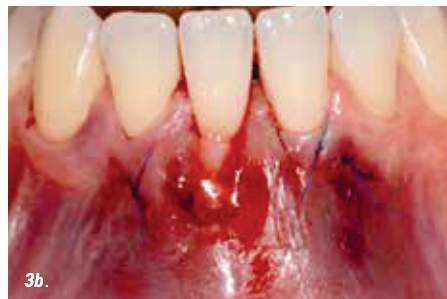

3b. Applied HYADENT BG in the tunnel.



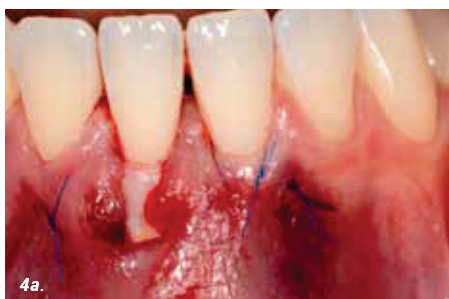

4a. Connective tissue graft fixed in the tunnel.



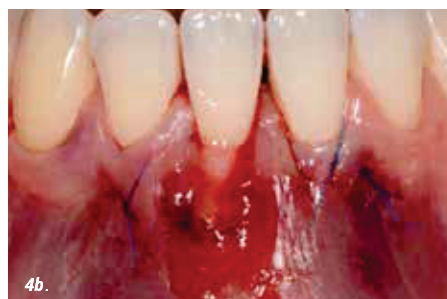

4b. Repeated application of HYADENT BG on the connective tissue graft.



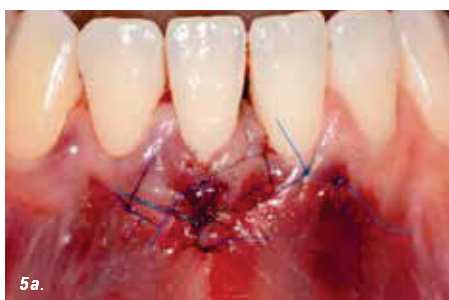

5a. Laterally closed tunnel.



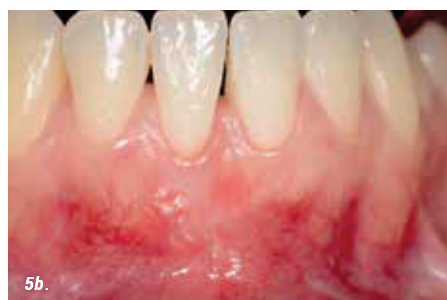

5b. Outcome after 6 month.